TESTICOLO

TESTICOLO

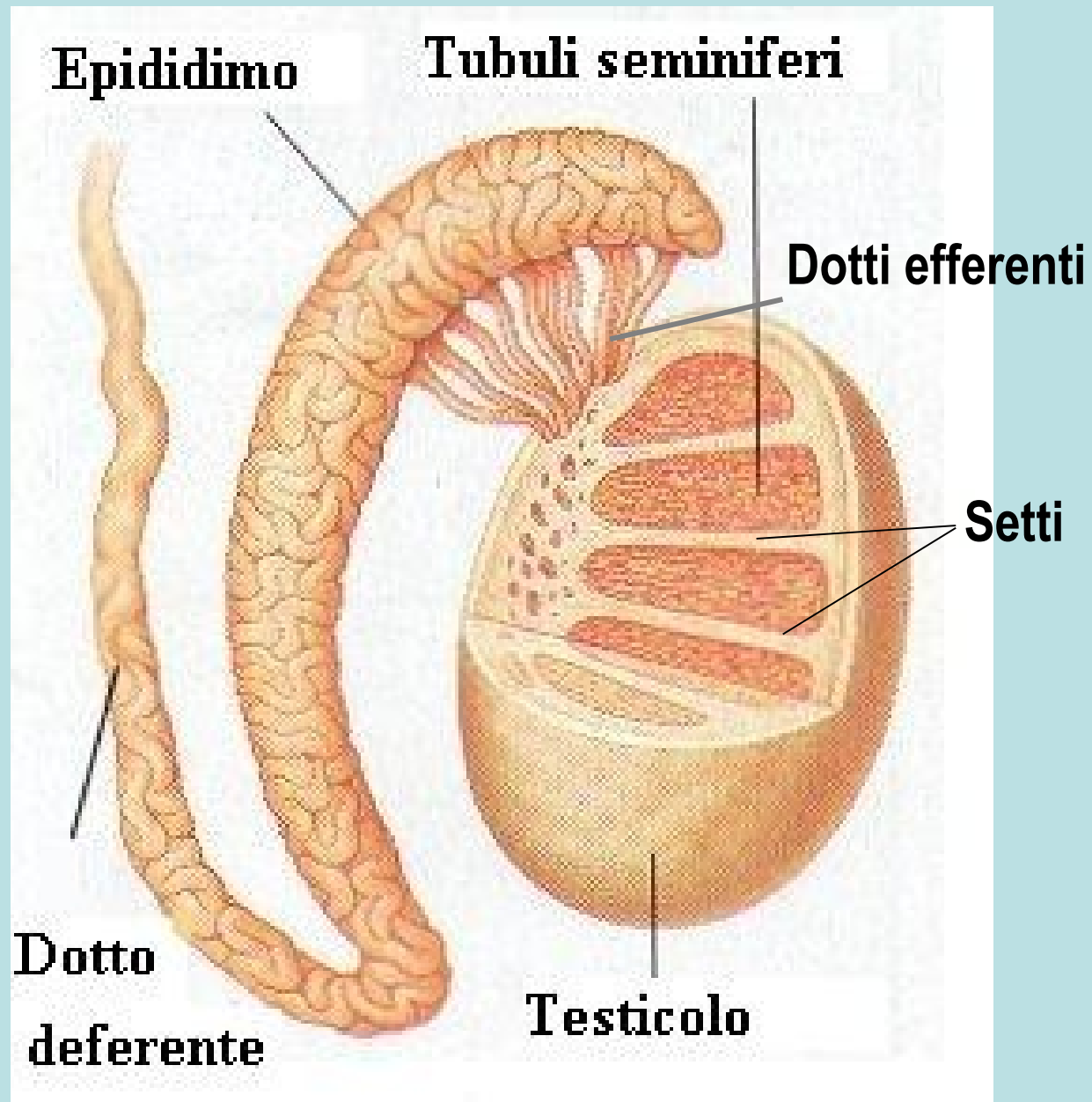

TESTICOLO

Epididimo

Tubuli seminiferi

Tonaca albuginea



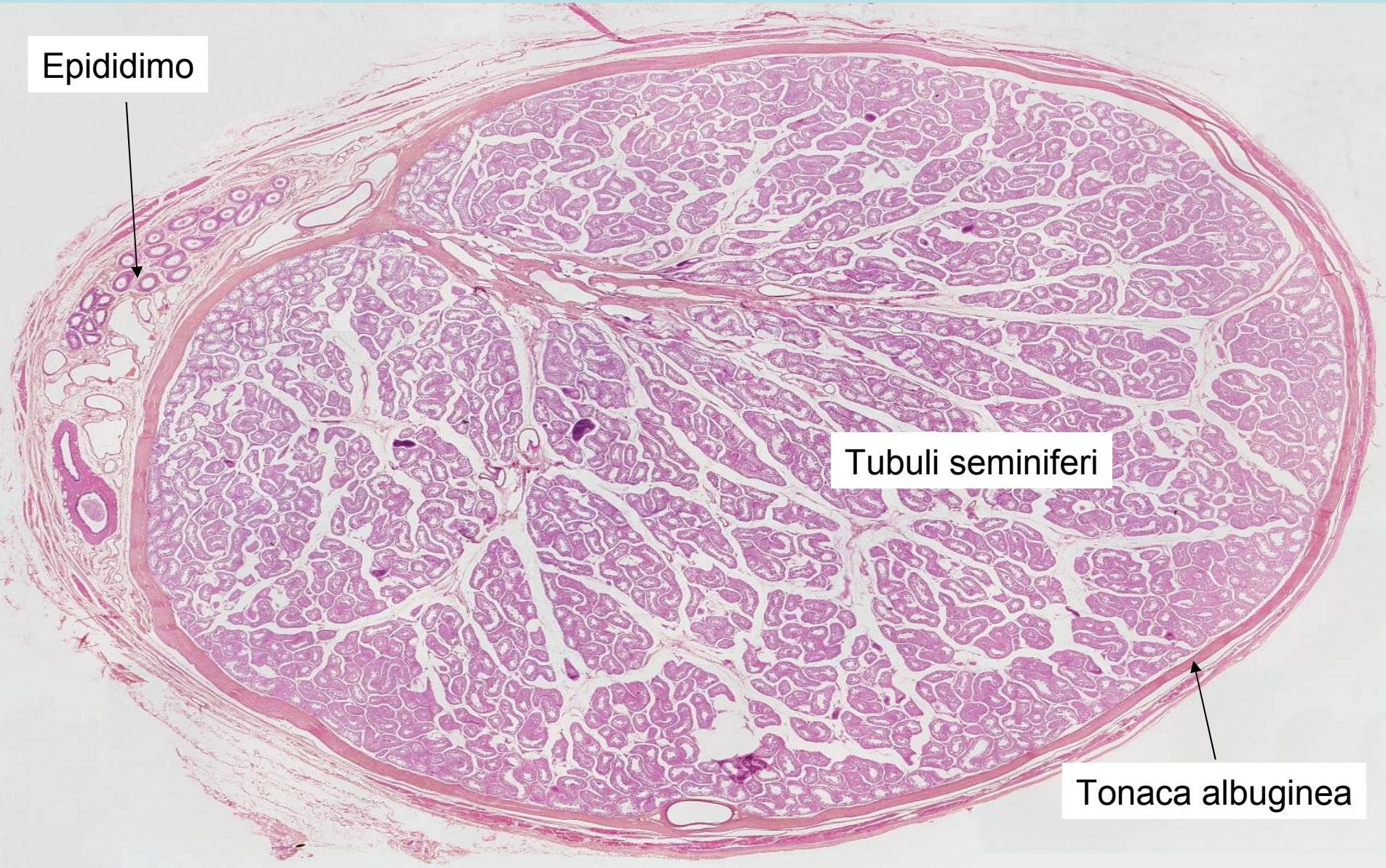

TESTICOLO

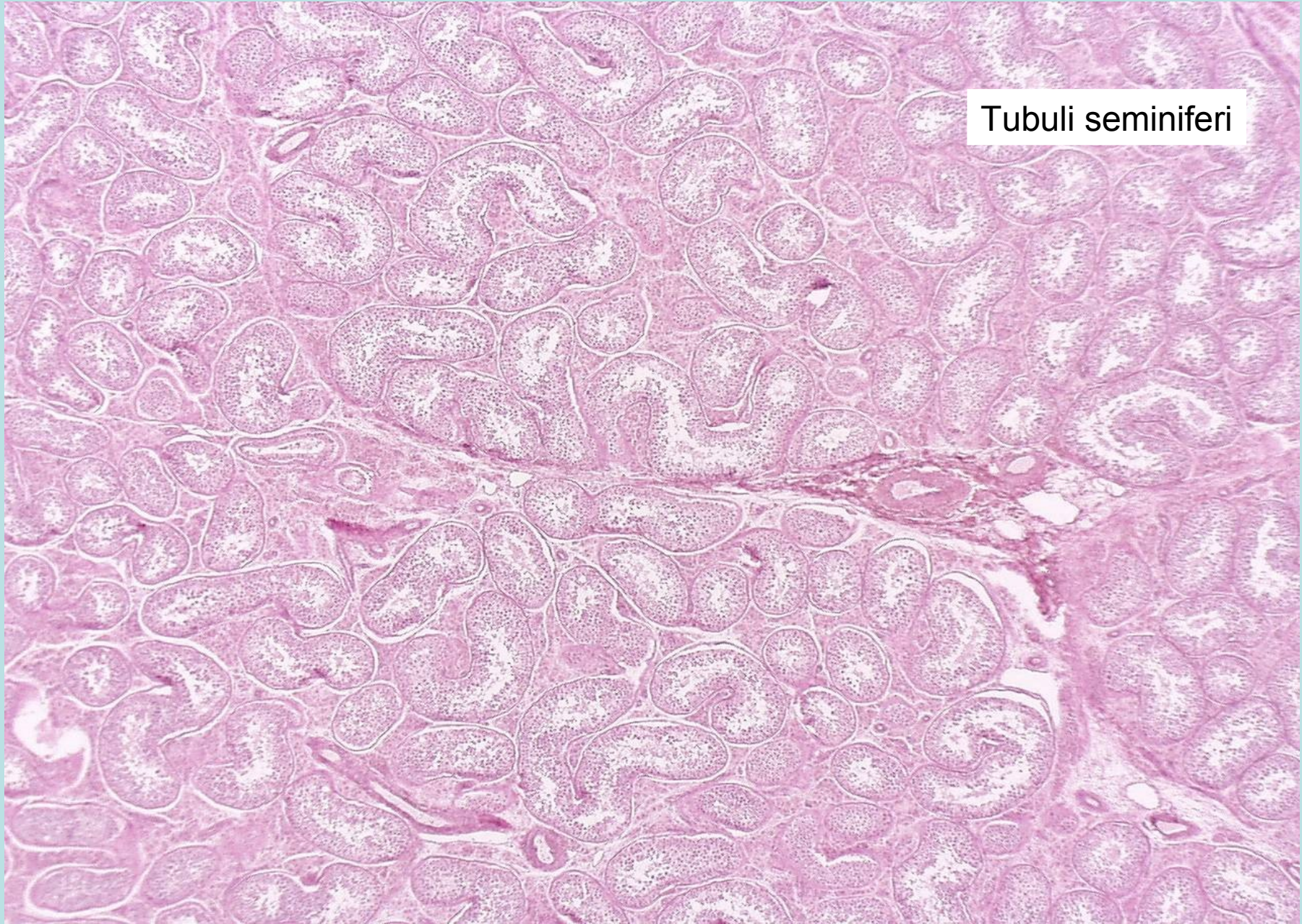

Tubuli seminiferi

TESTICOLO



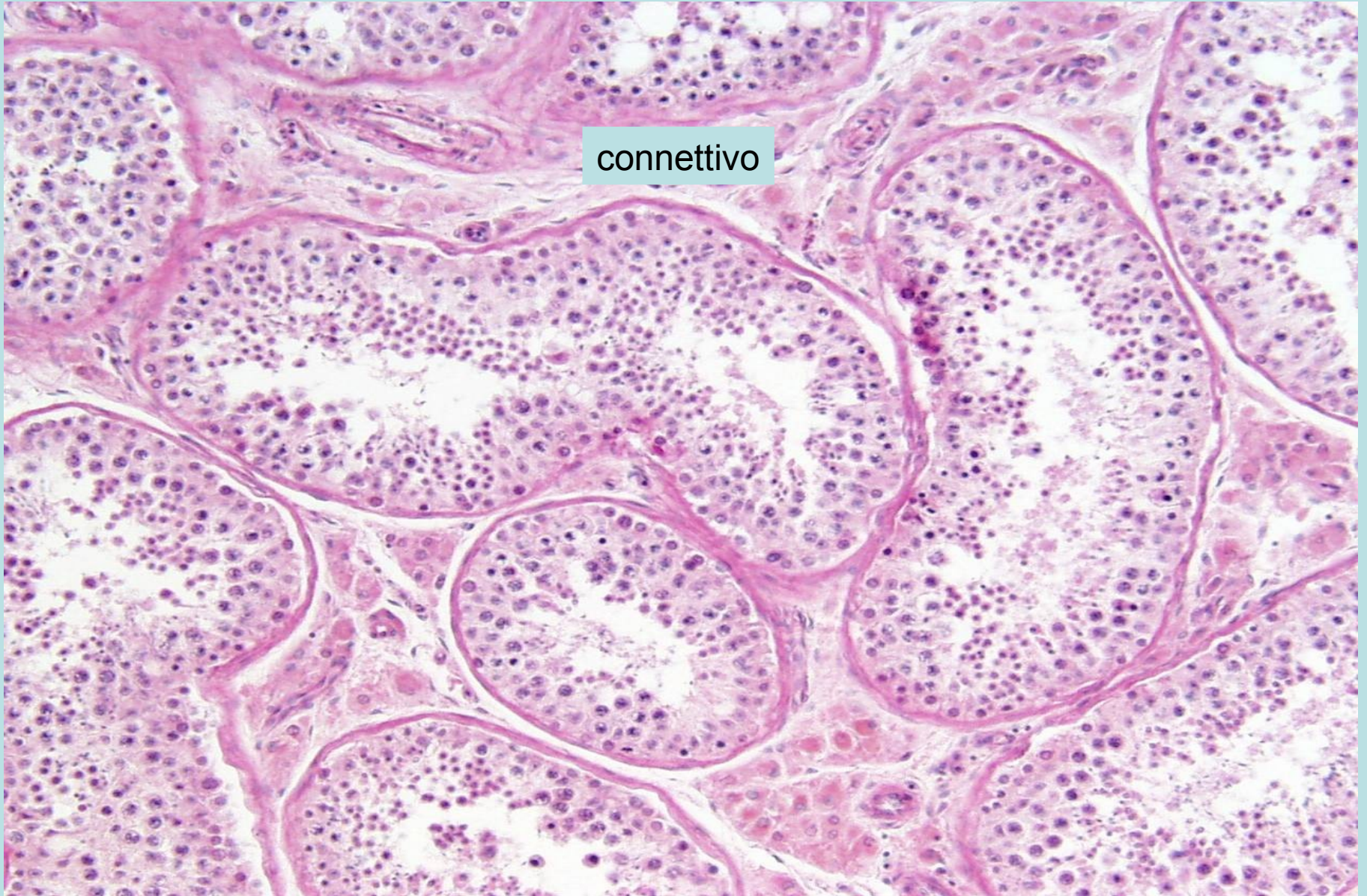

TESTICOLO



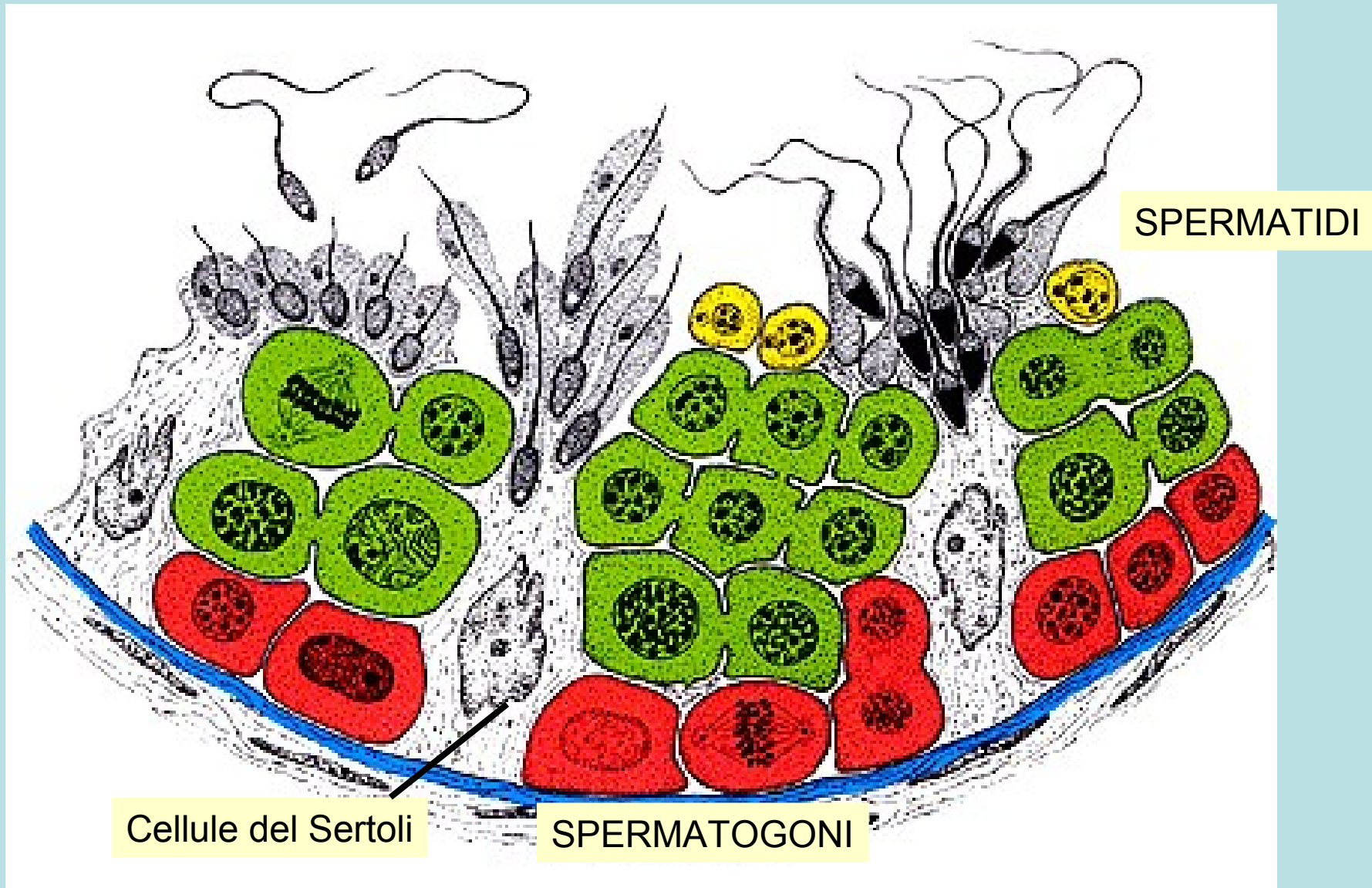

spermatogonio A scuro



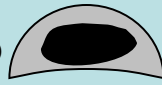

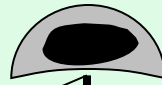

spermatogonio A scuro



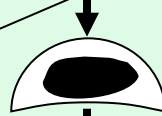

1 spermatogonio A1 (chiaro)



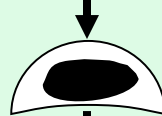

2 spermatogoni A2



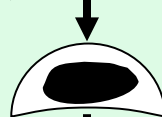

4 spermatogoni A3



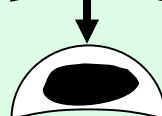

8 spermatogoni A4



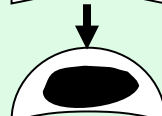

16 spermatogoni intermedi



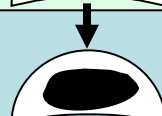

32 spermatogoni B



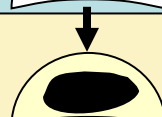

64 spermatociti primari



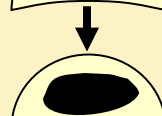

128 spermatociti secondari



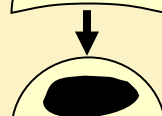

256 spermatidi

256 spermatozoi

SPERMIOISTOGENESI

MEIOSI

TESTICOLO



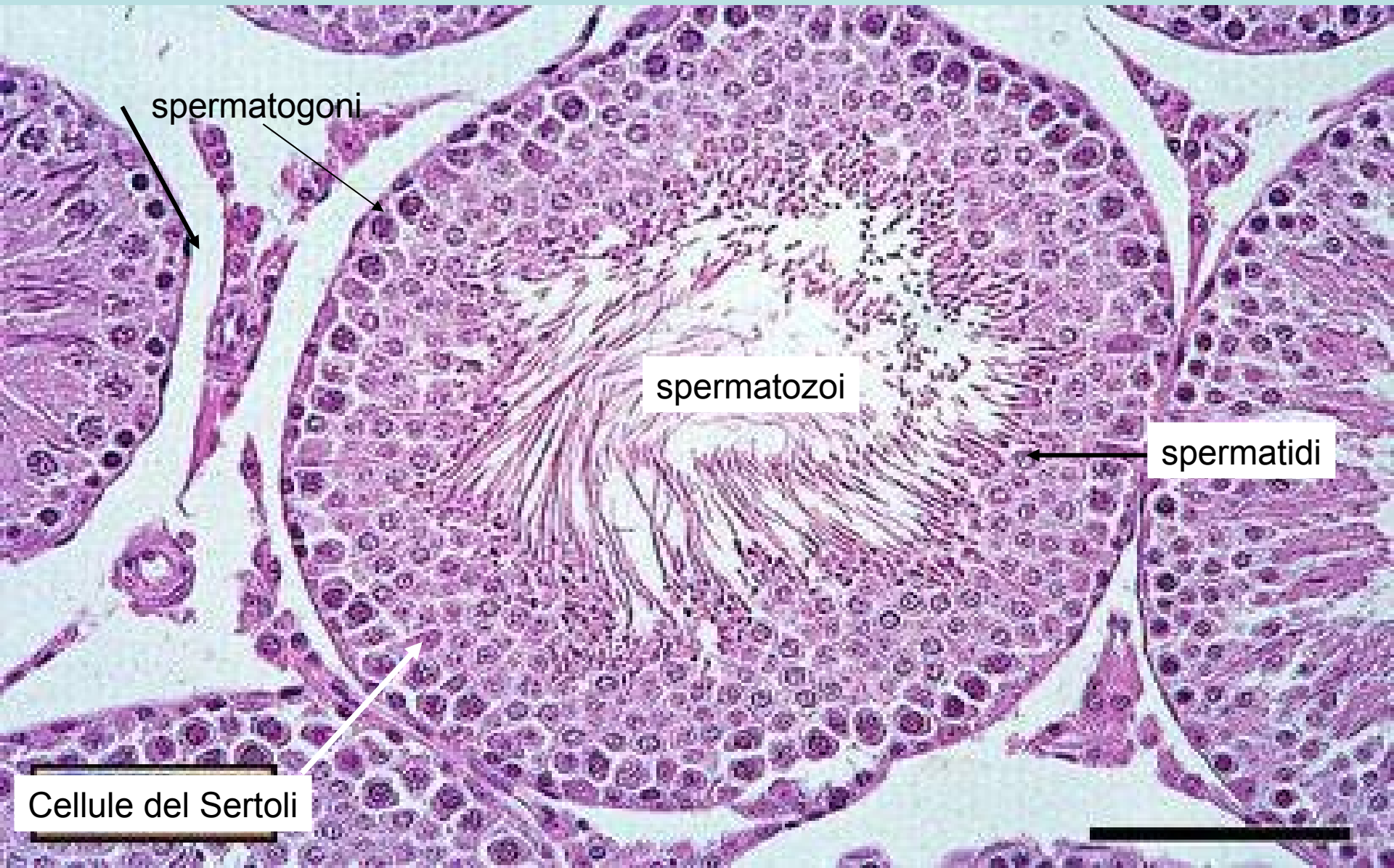

spermatogoni

spermatozoi

spermatidi

Cellule del Sertoli

TESTICOLO



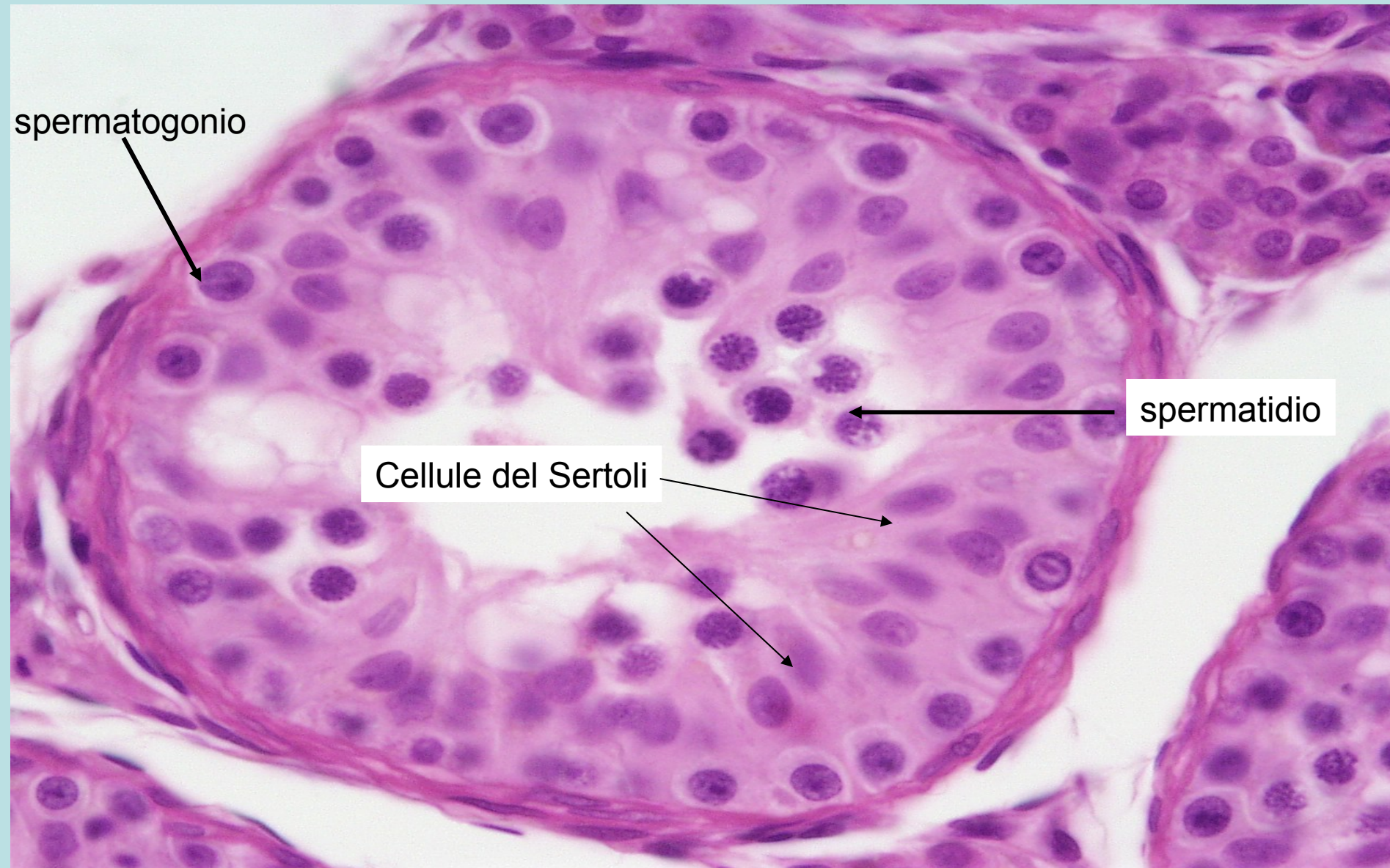

TESTICOLO



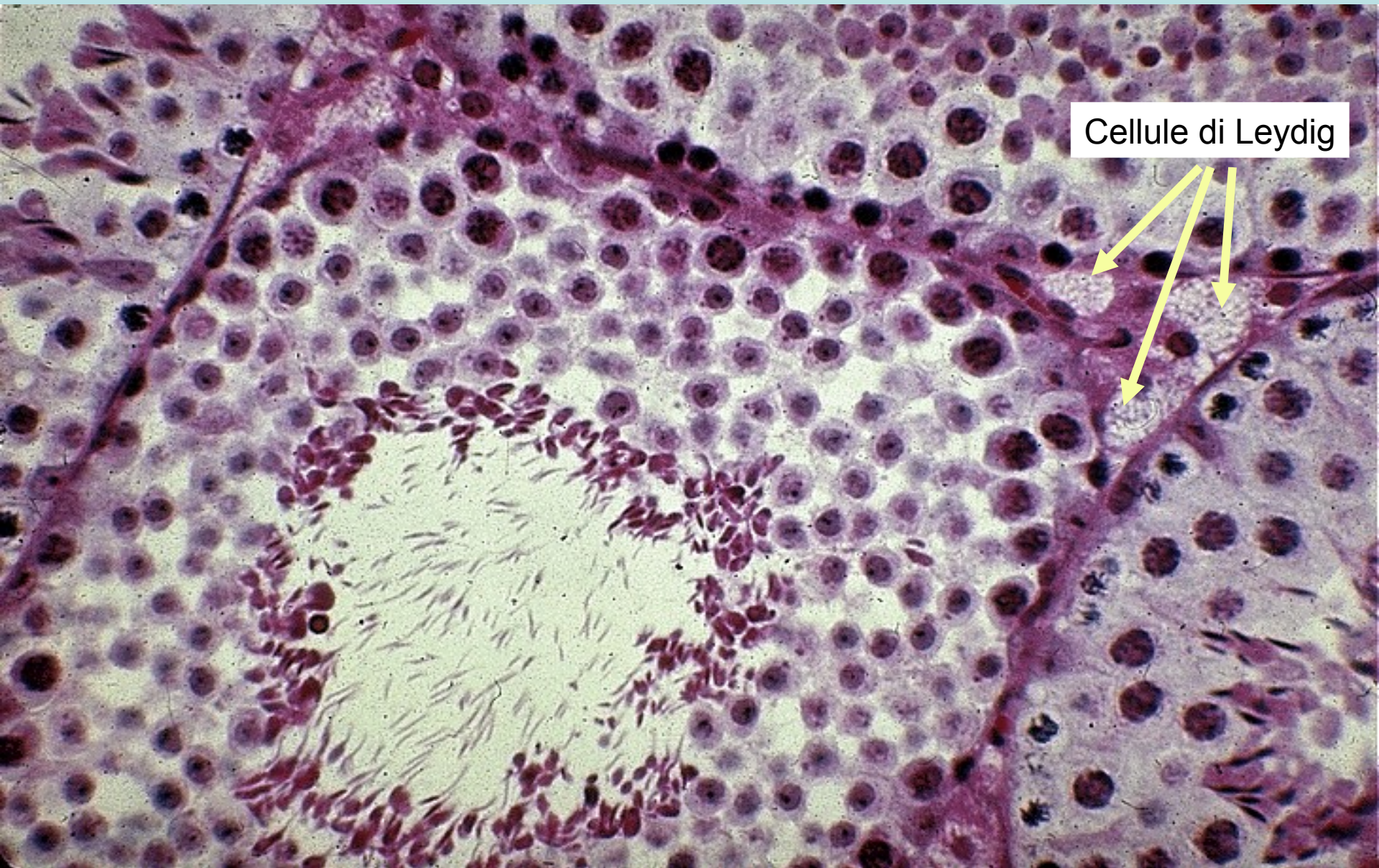

TESTICOLO



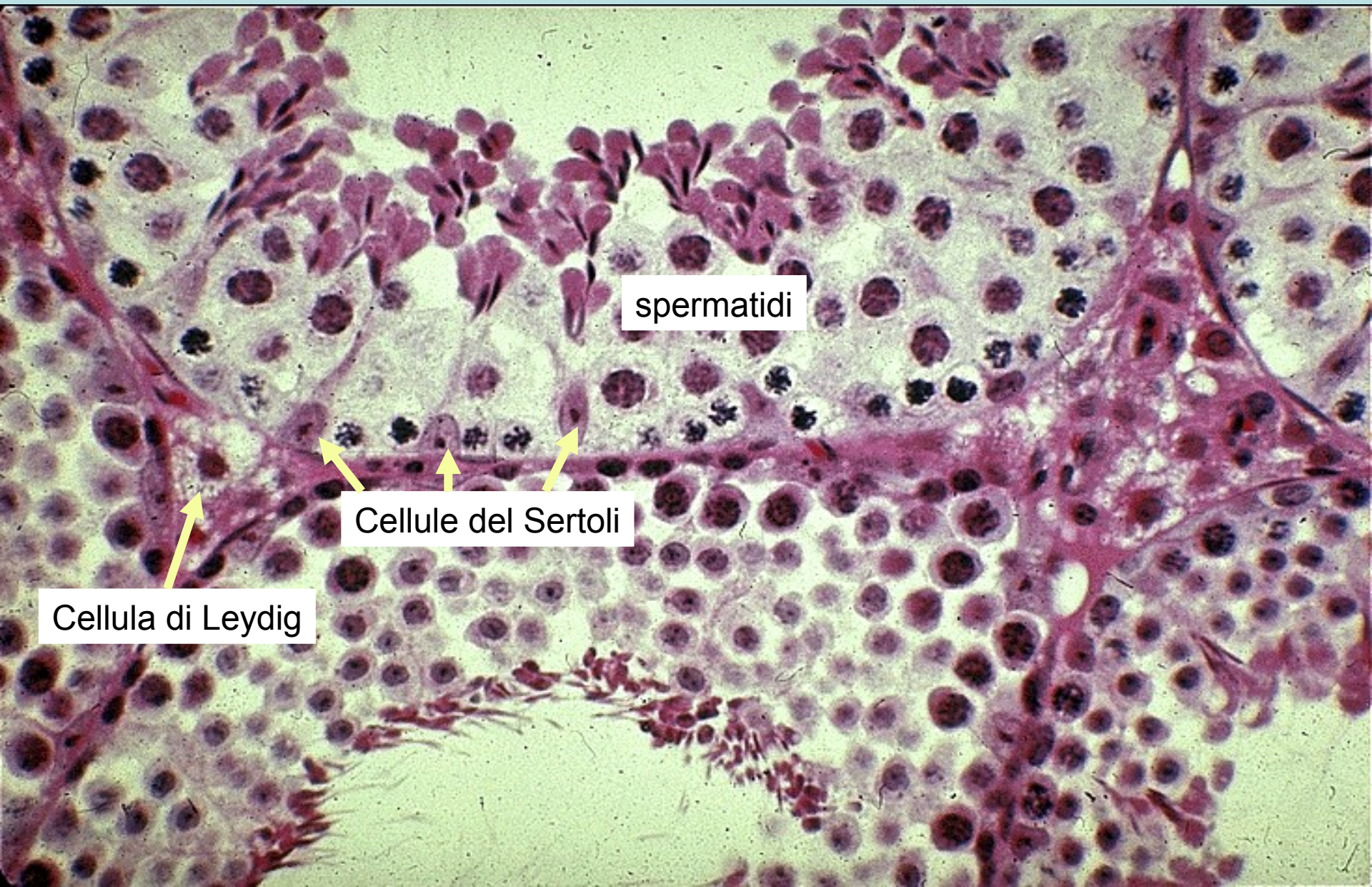

spermatidi

Cellule del Sertoli

Cellula di Leydig

TESTICOLO

Tubulo
seminifero

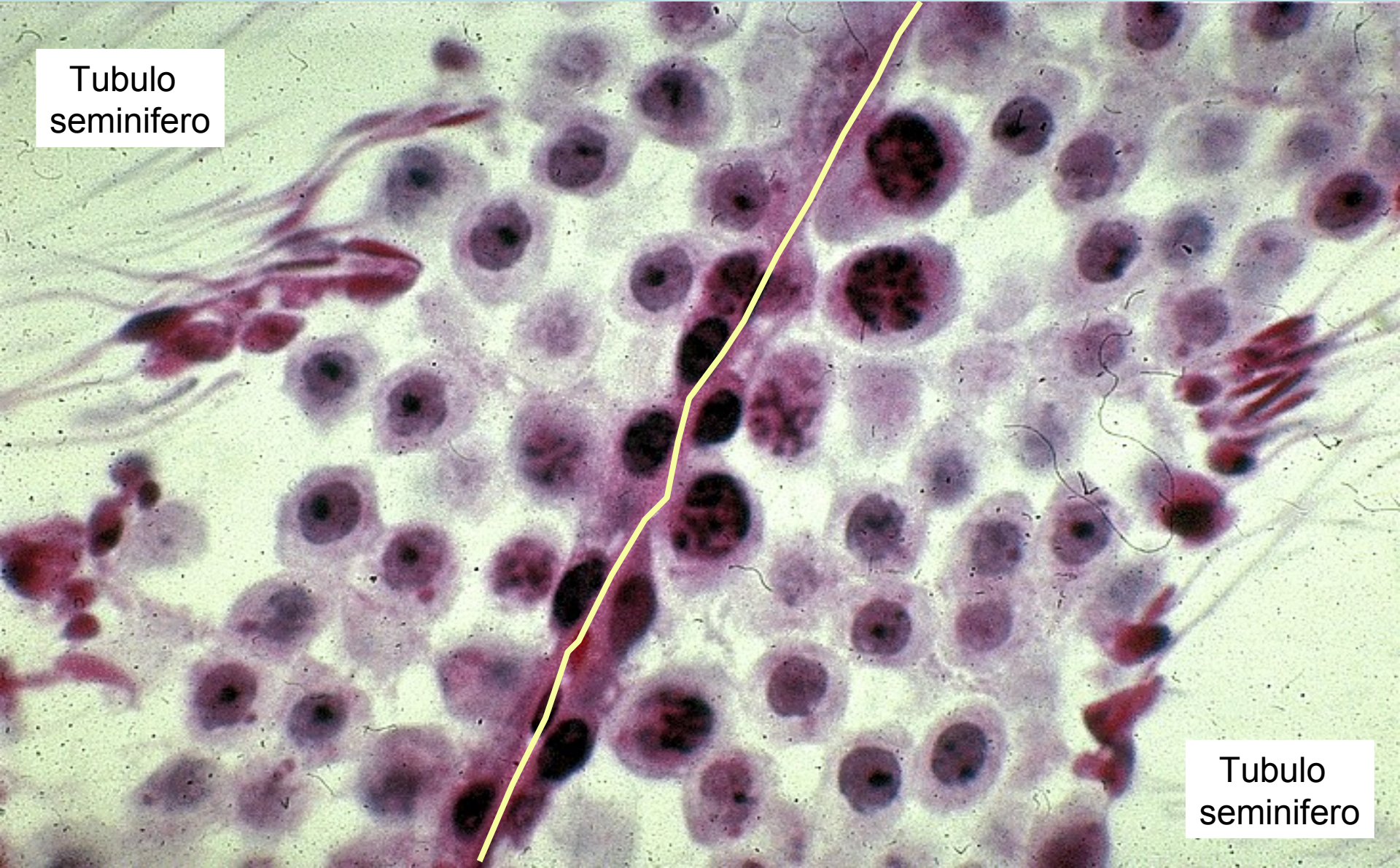

Tubulo
seminifero

TESTICOLO - SPERMIOISTOGENESI

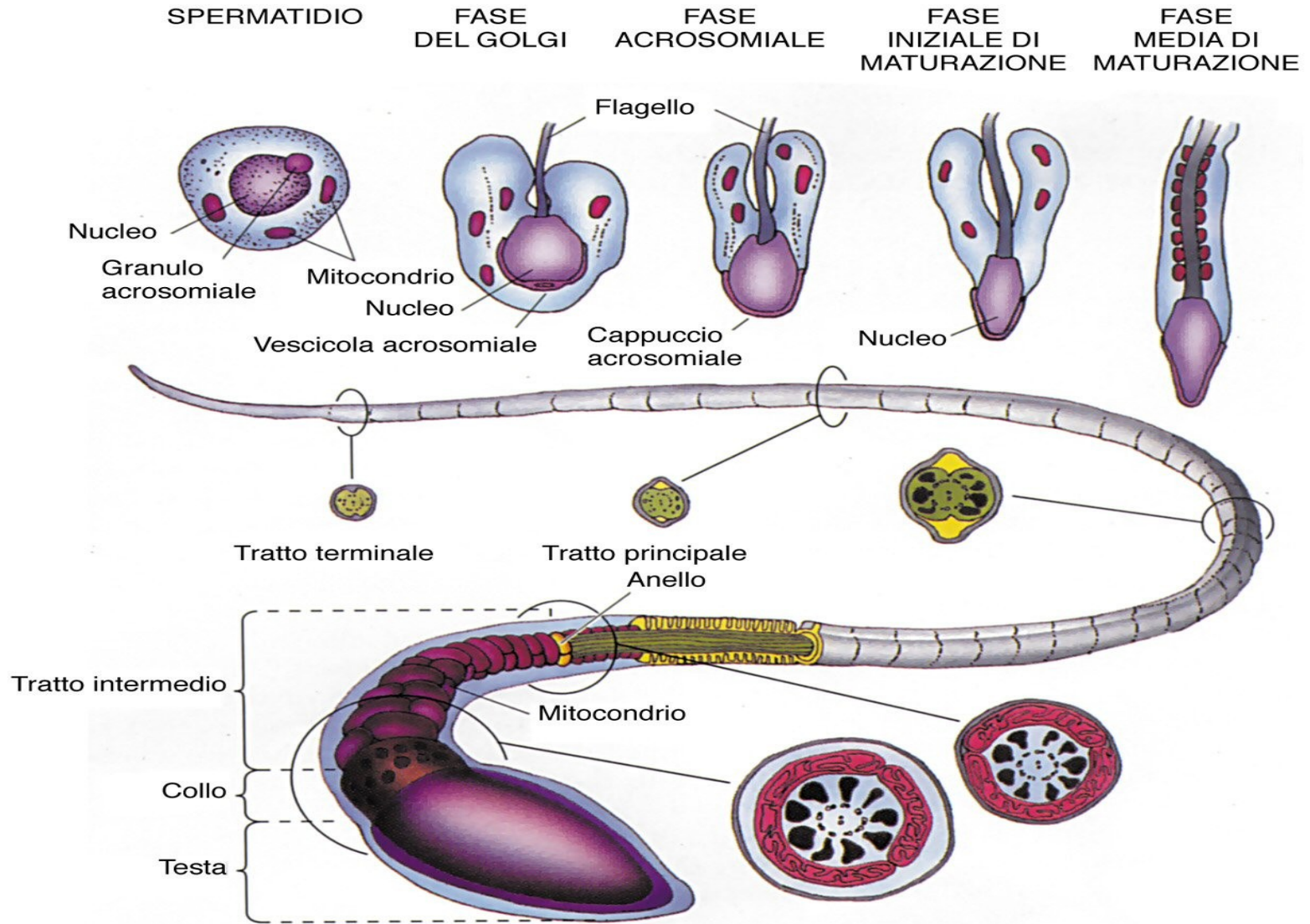

TESTICOLO – CELLULE DI LEYDIG (TESTOSTERONE)

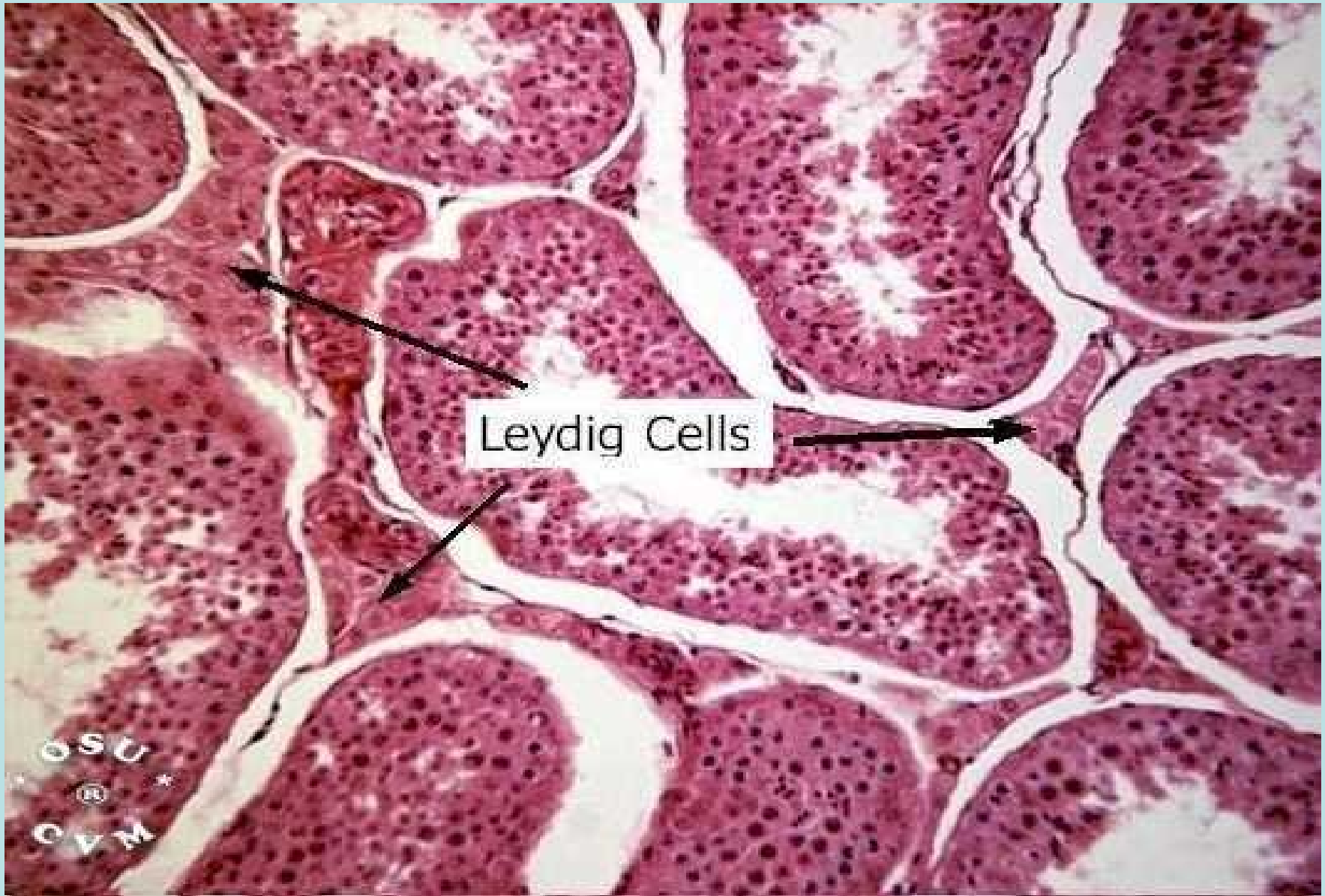

OVAIO

OVAIO



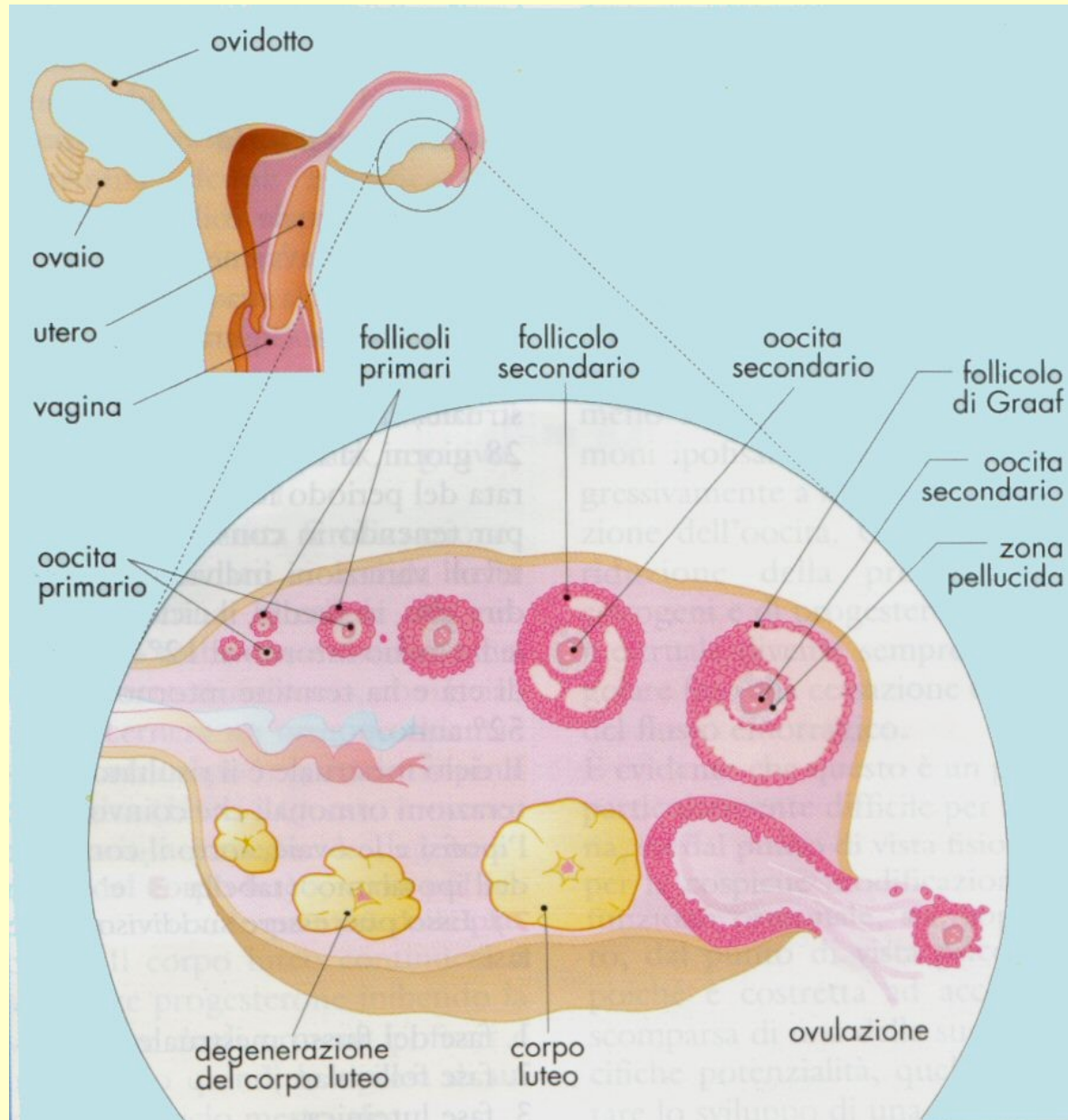

OVAIO



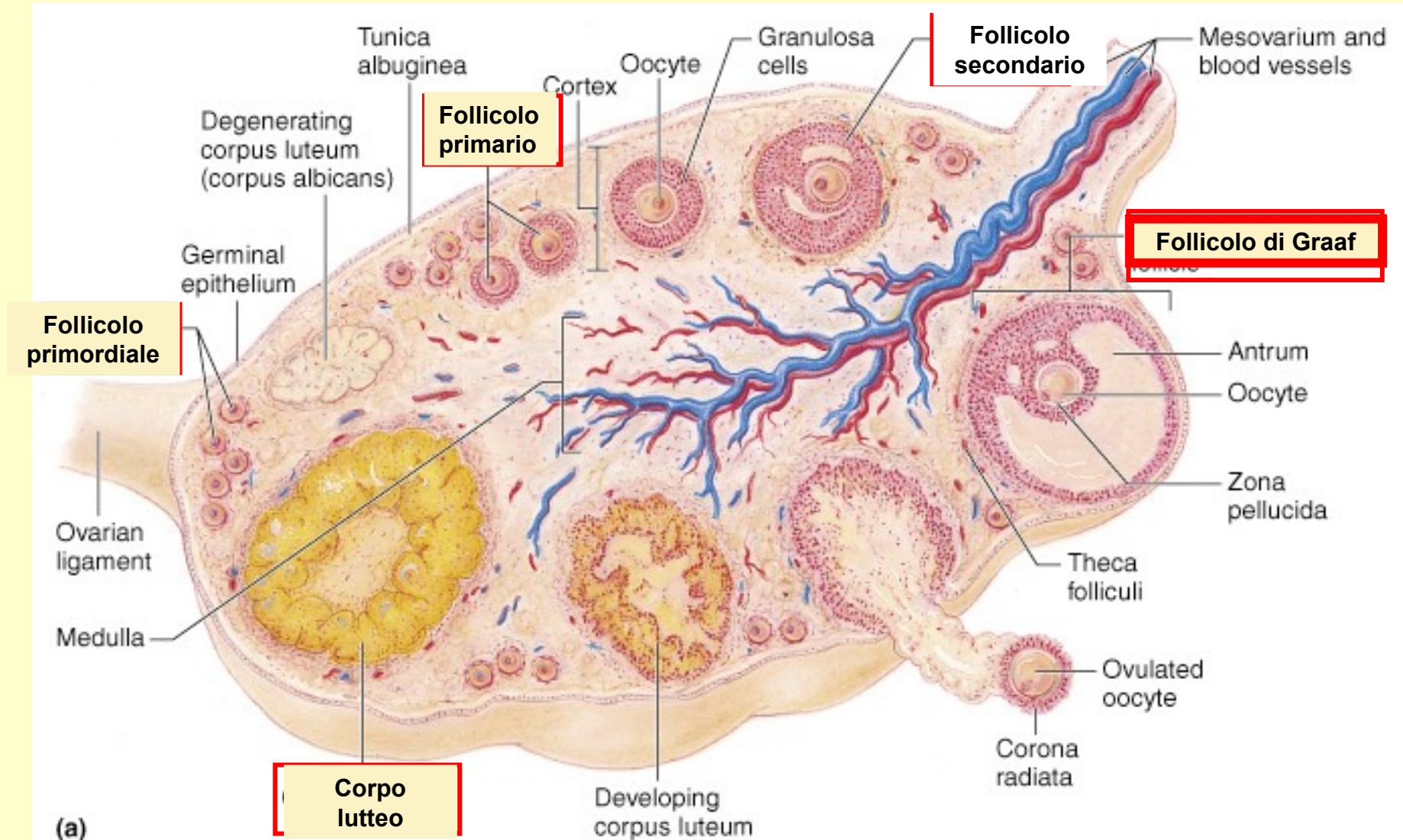

OVAIO



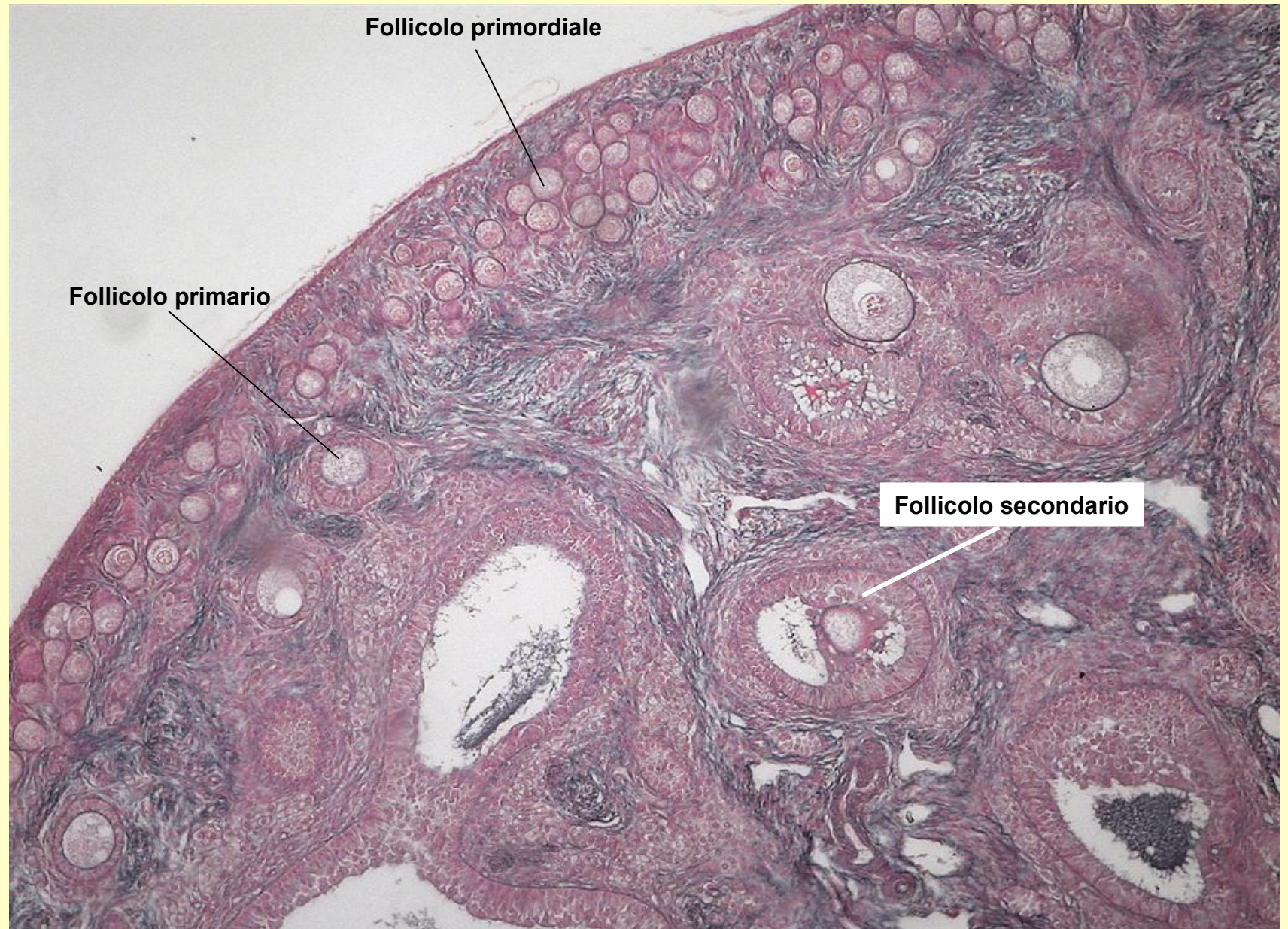

OVAIO - Follicolo di Graaf



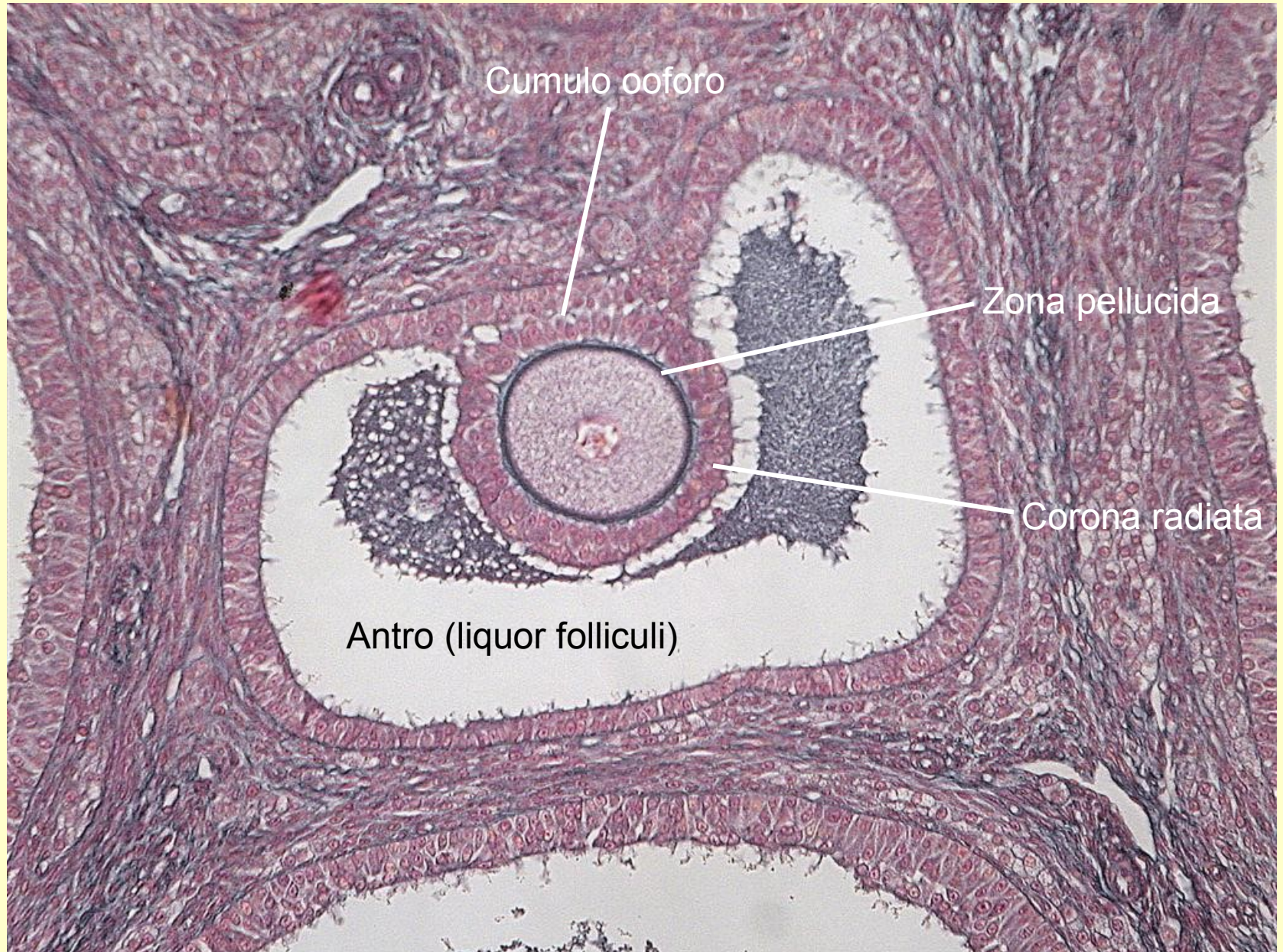

OVAIO - Follicolo di Graaf



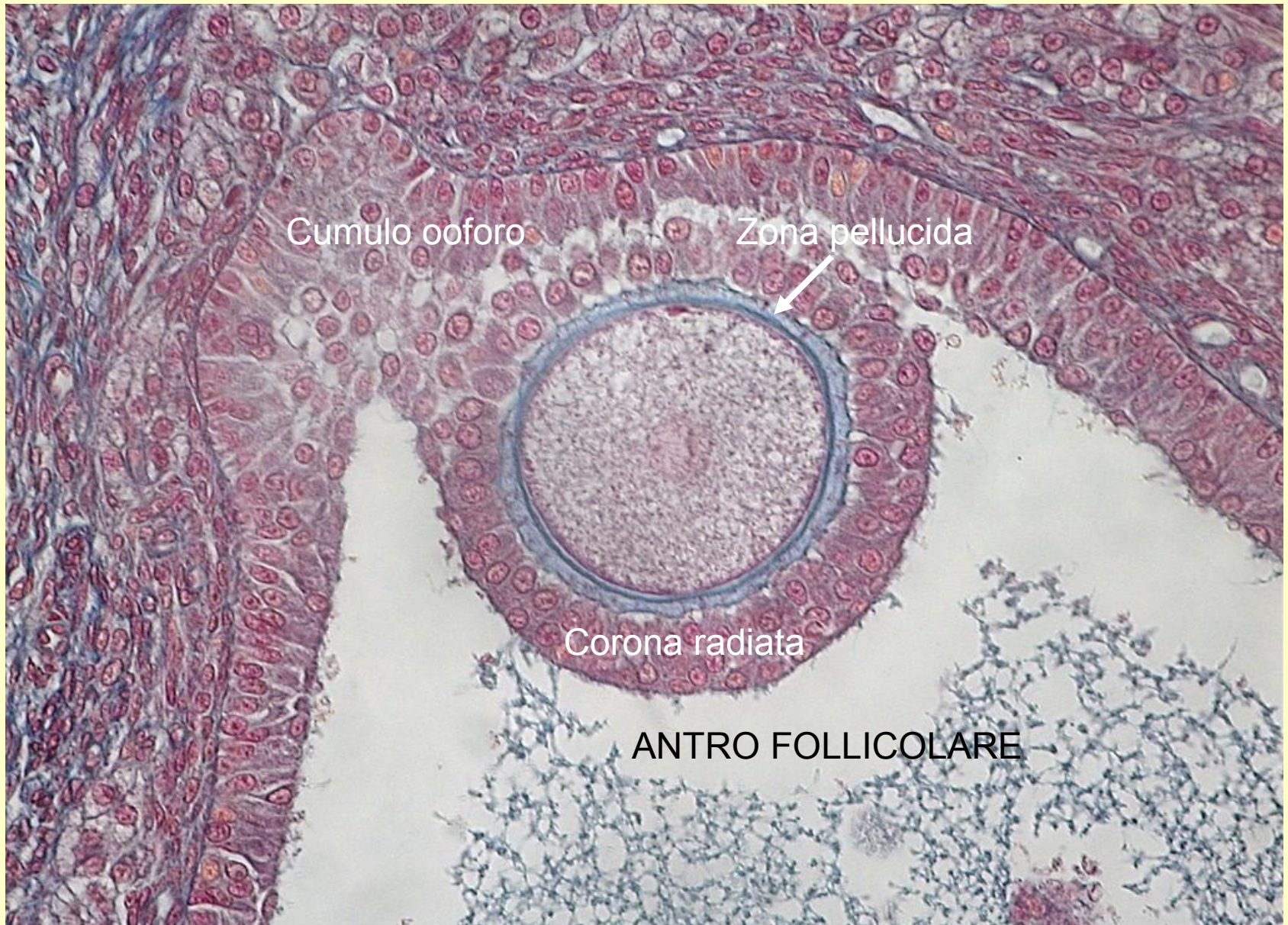

OVAIO Follicolo di Graaf



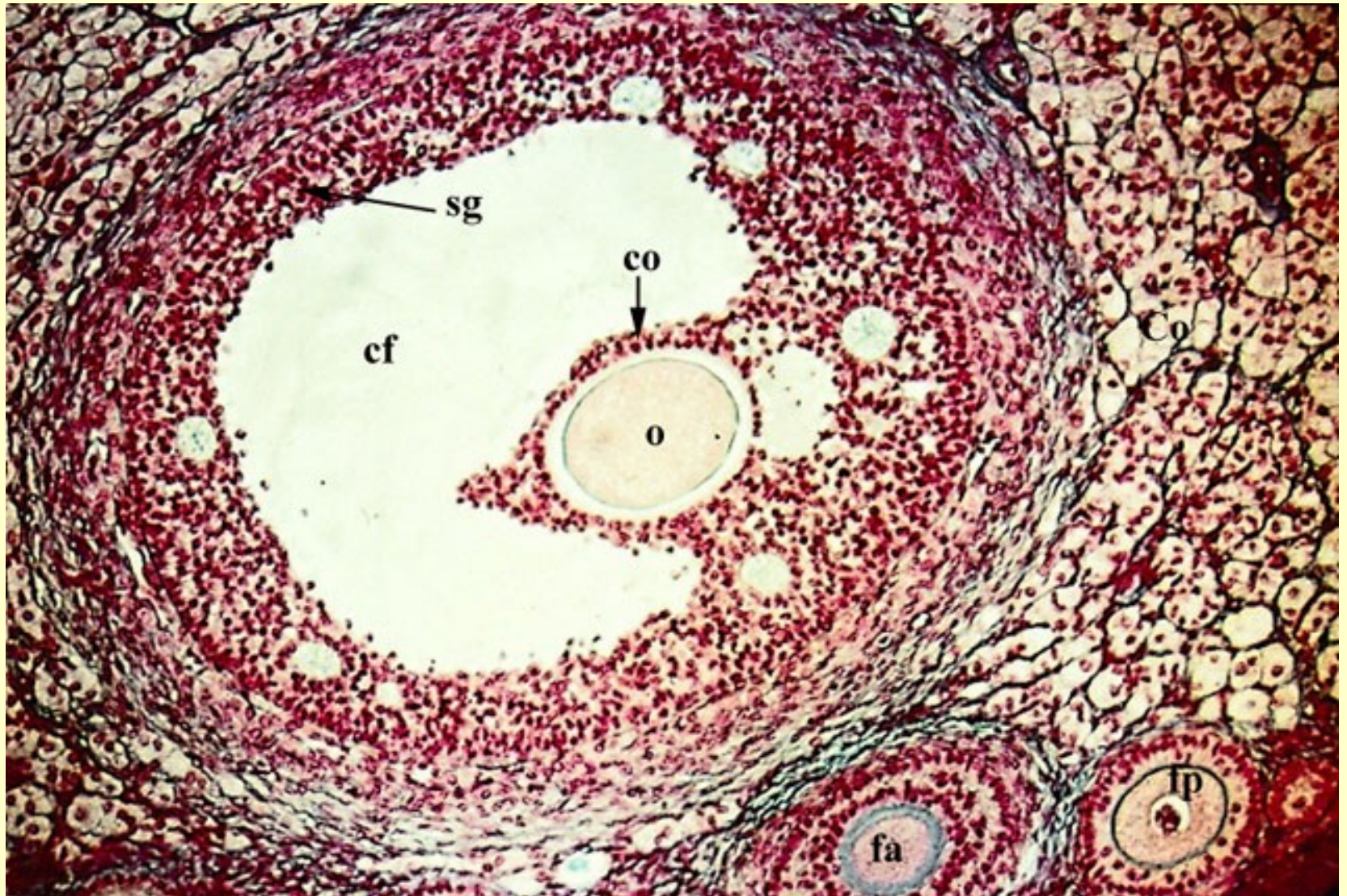

OVAIO - Follicolo di Graaf



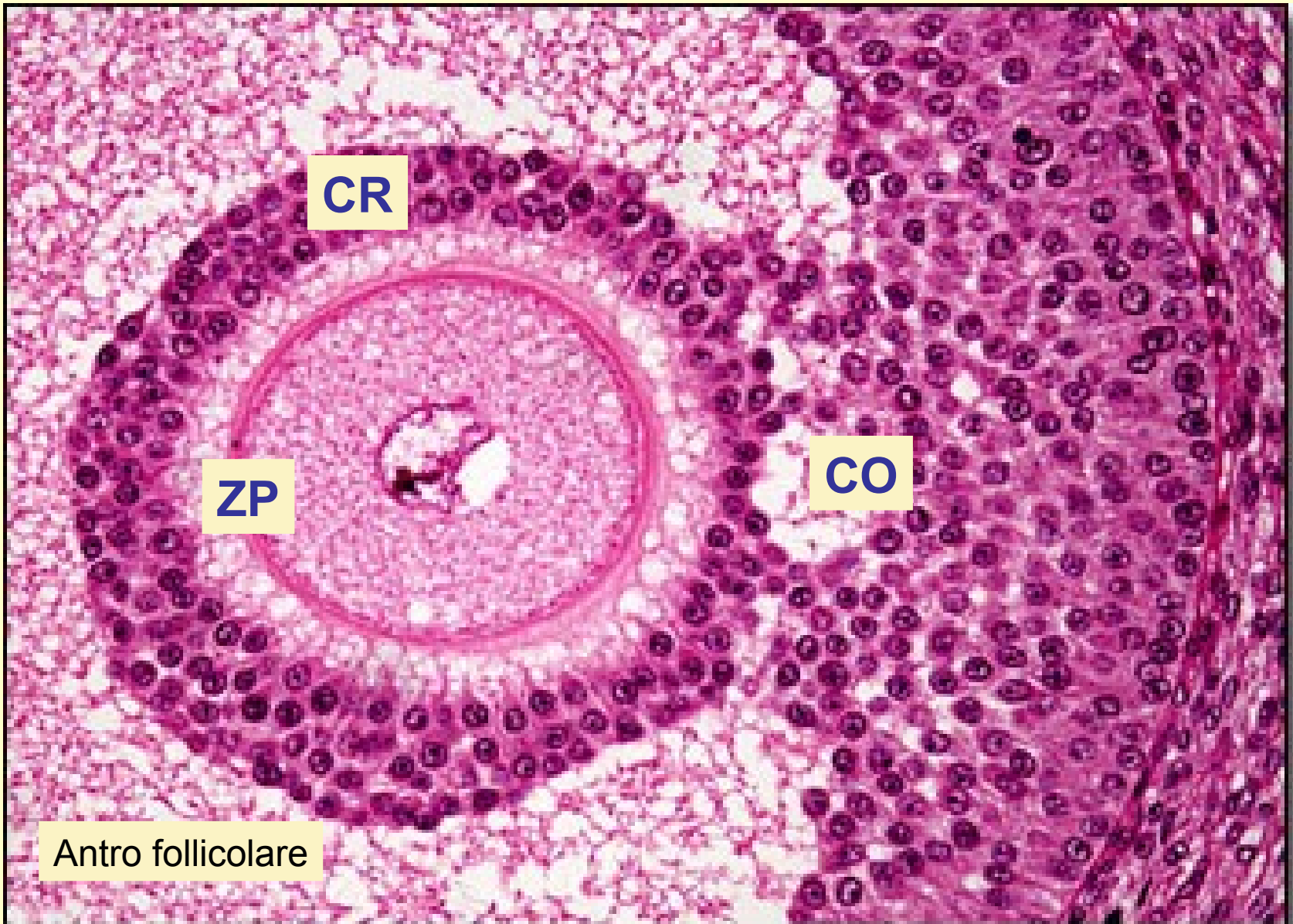

OVAIO – corpo luteo

gravidico

corpus albicans

